

Femme de 82 ans

Dyspnée



Suspicion d'embolie pulmonaire

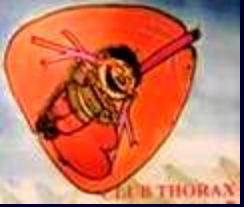

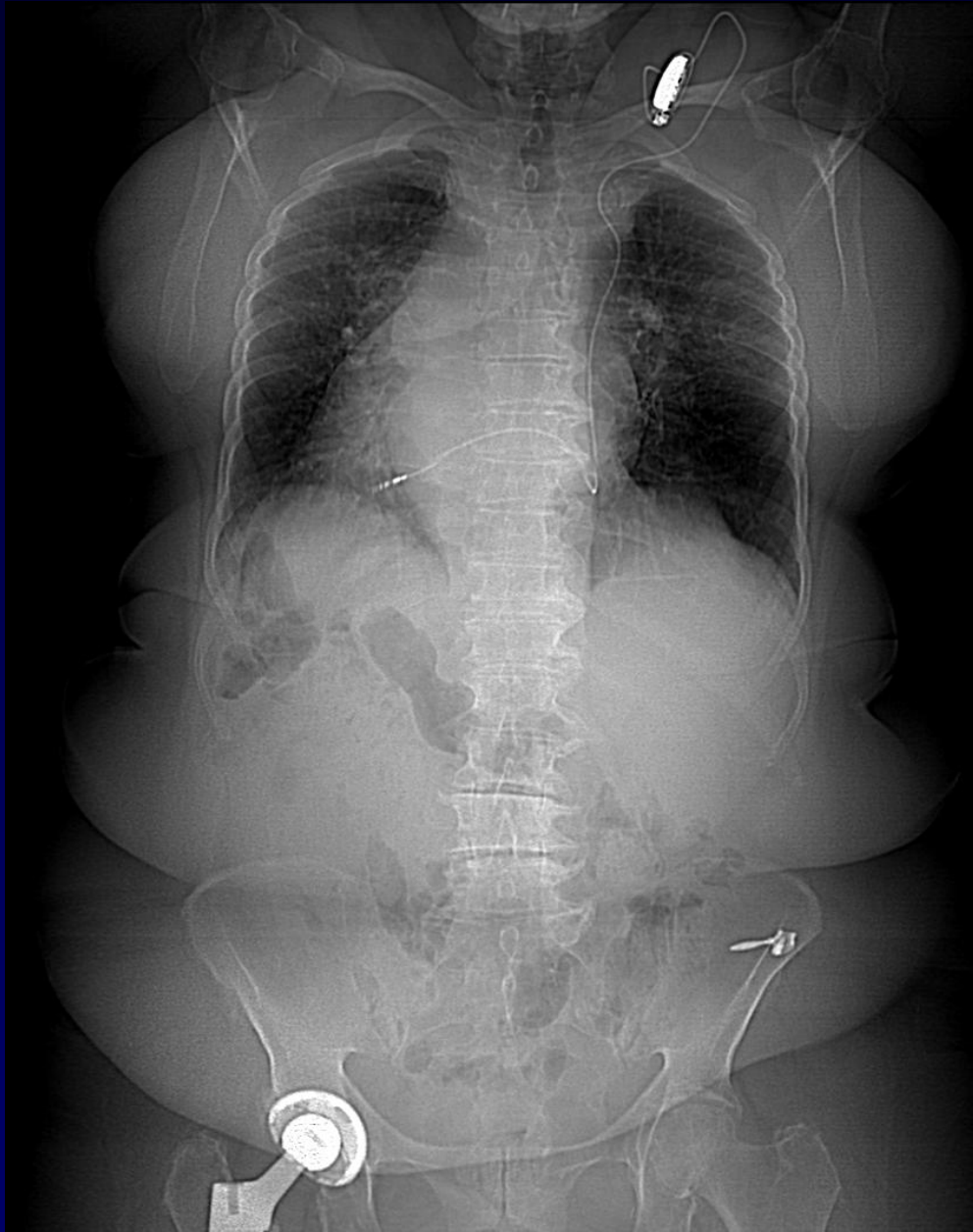

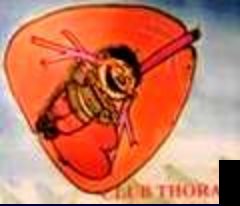

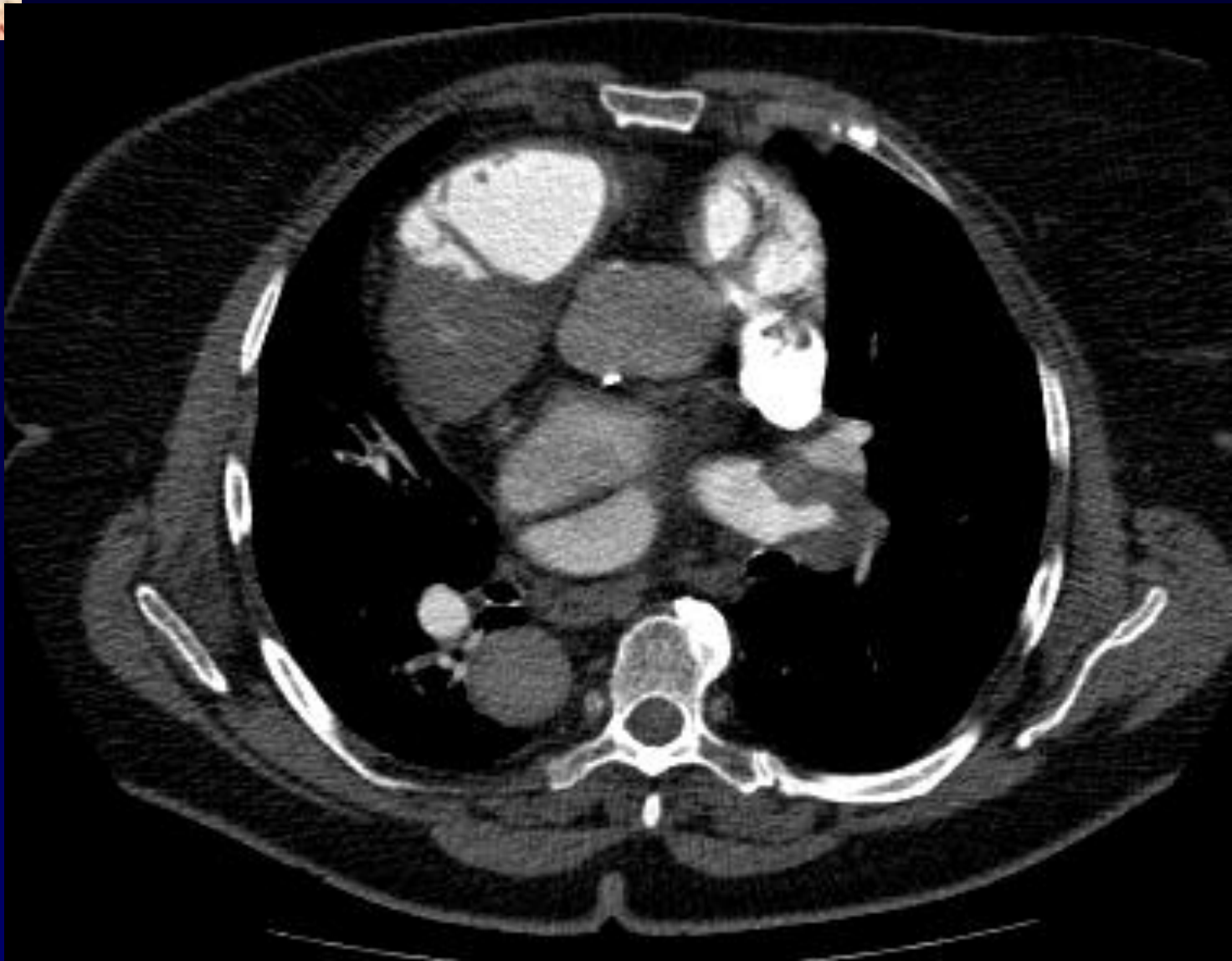

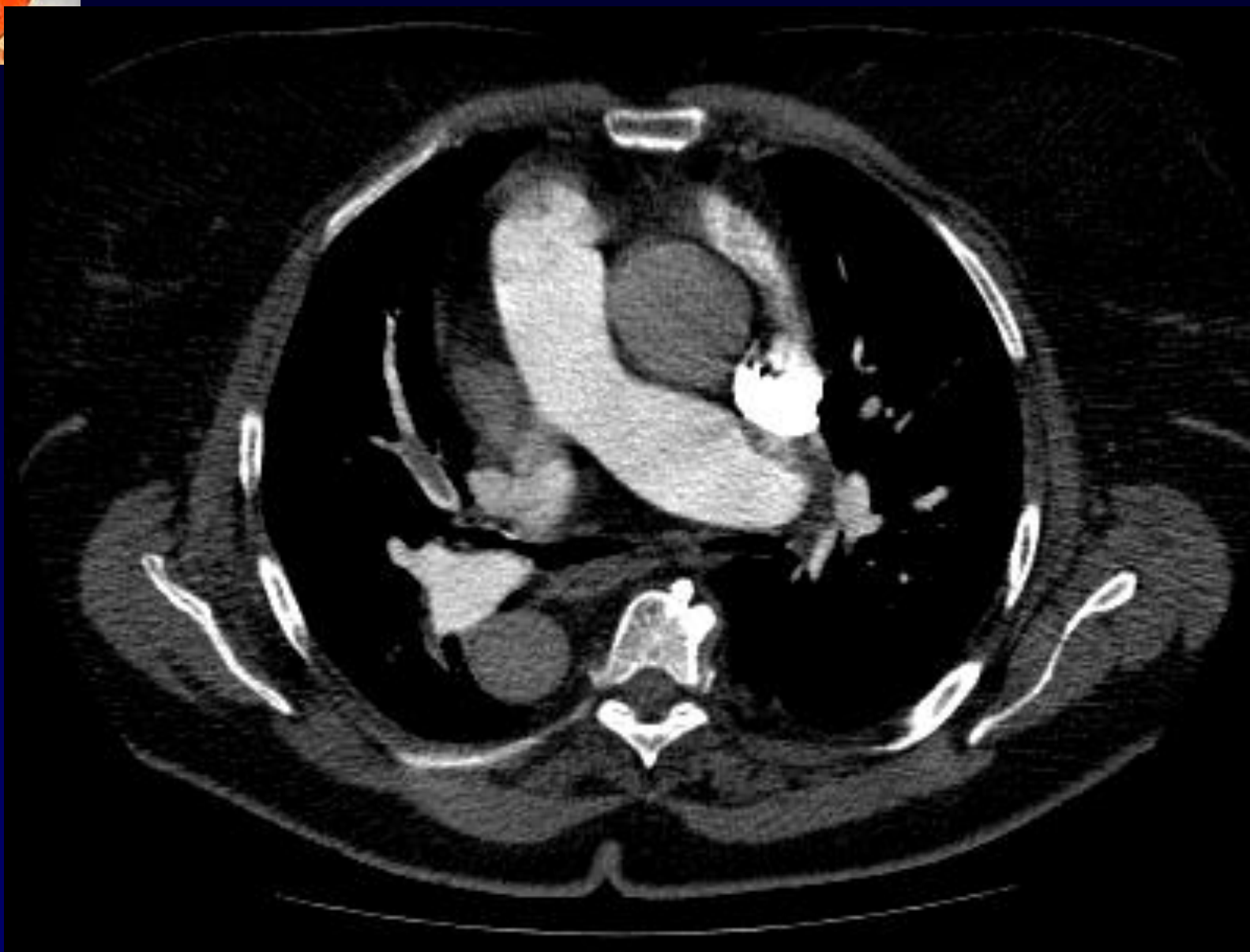

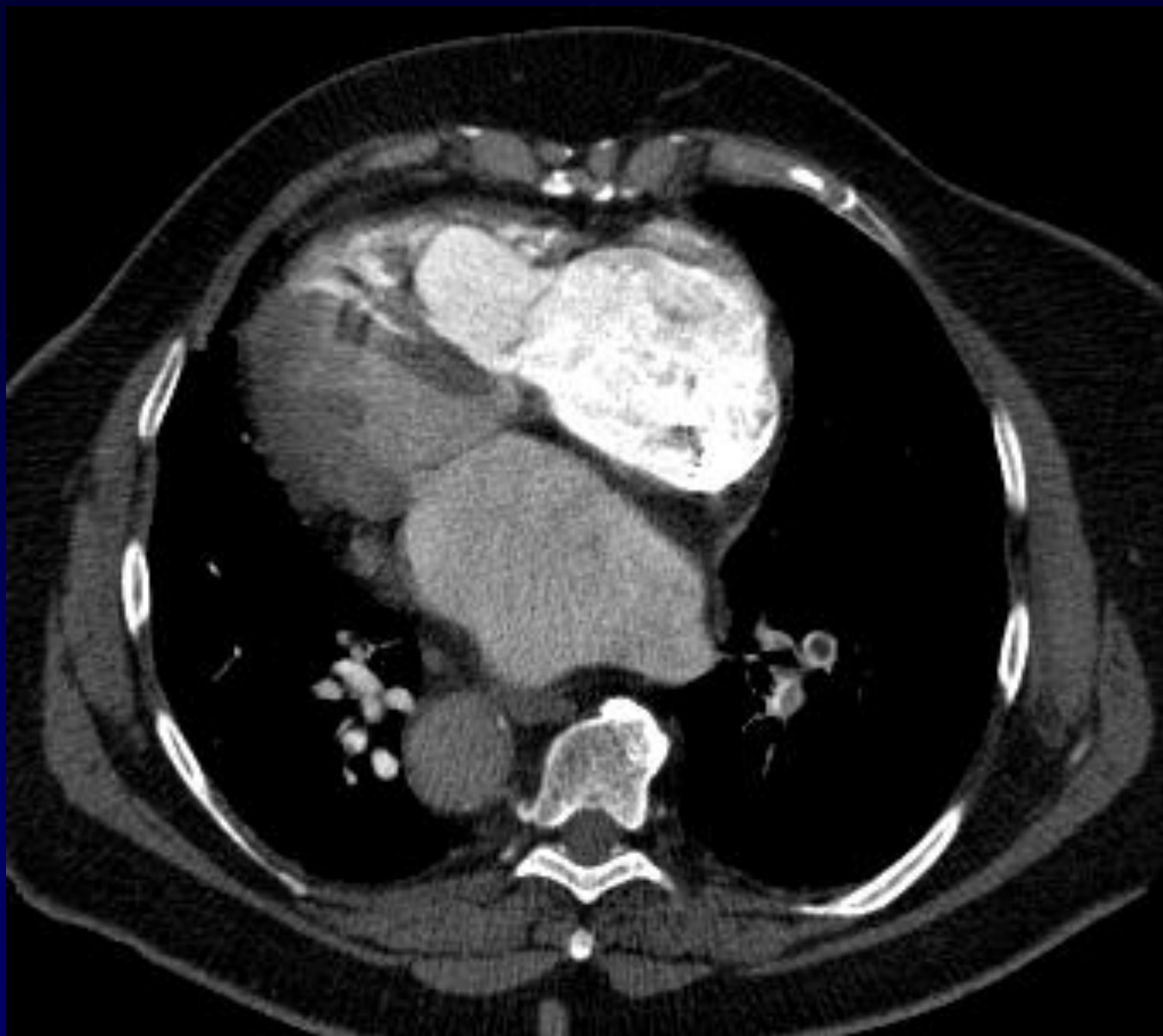

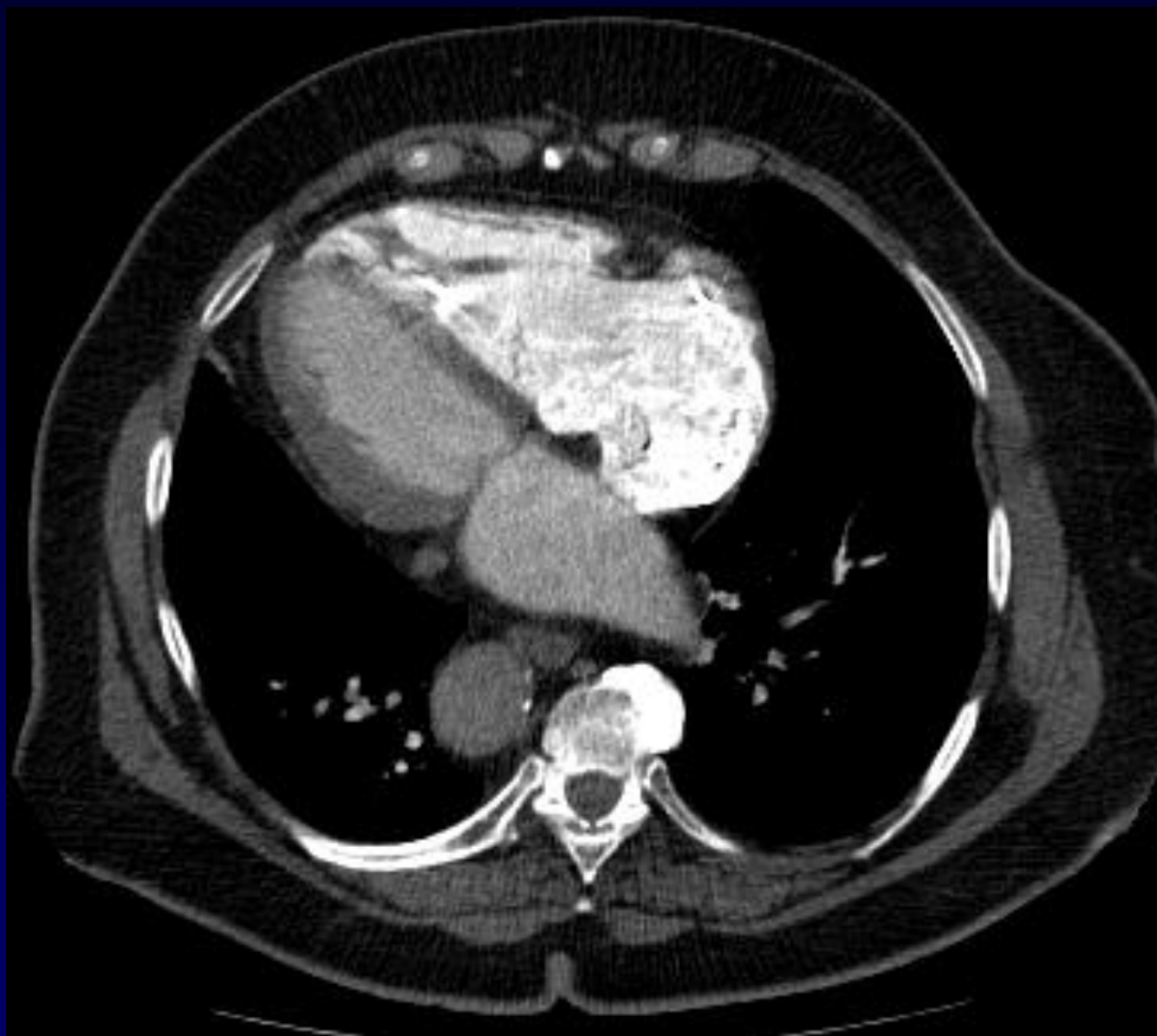

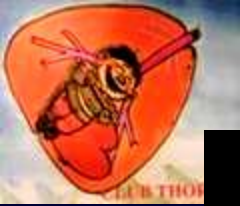

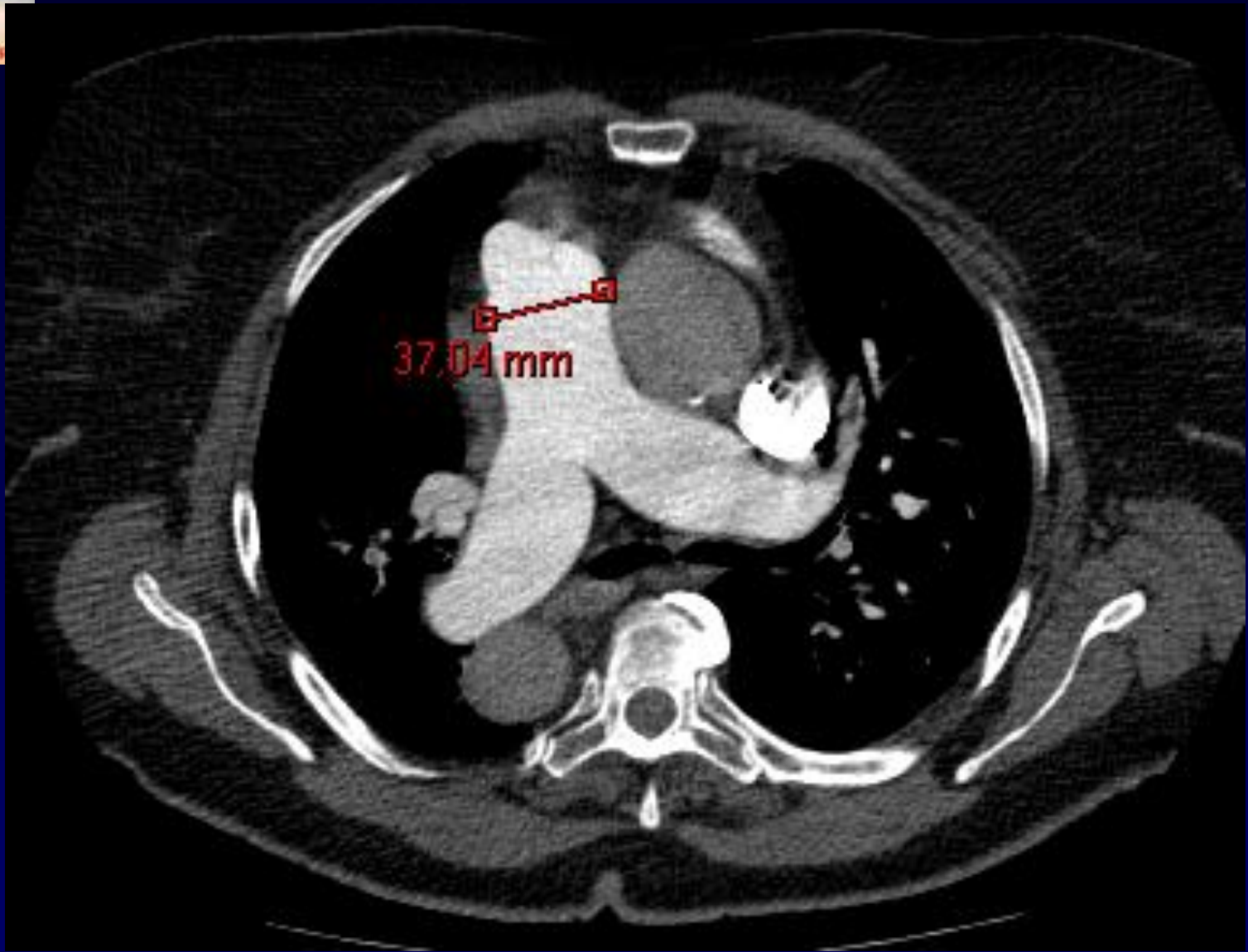

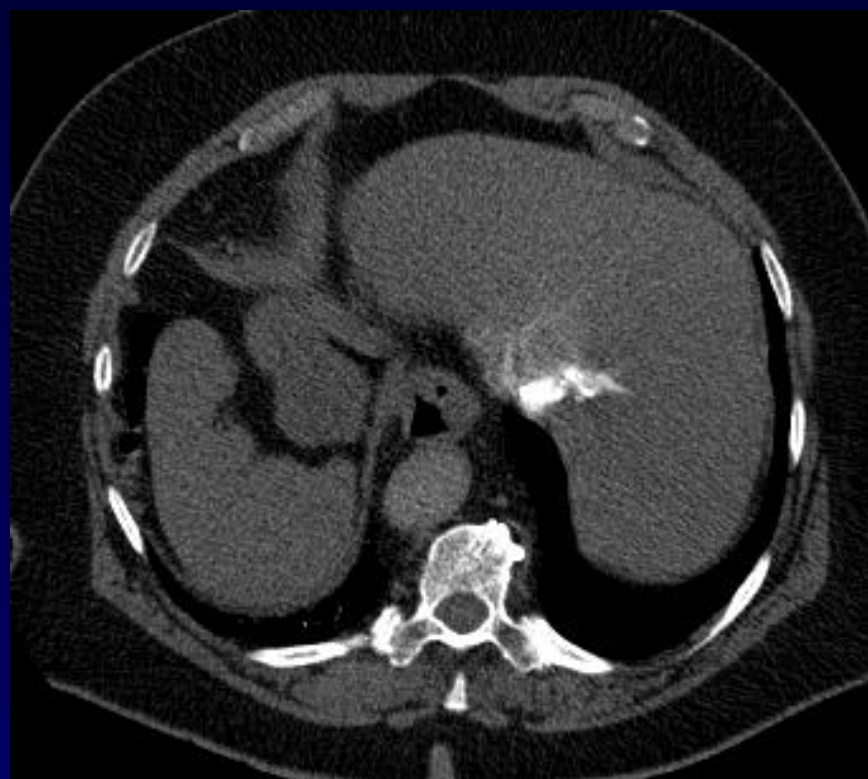

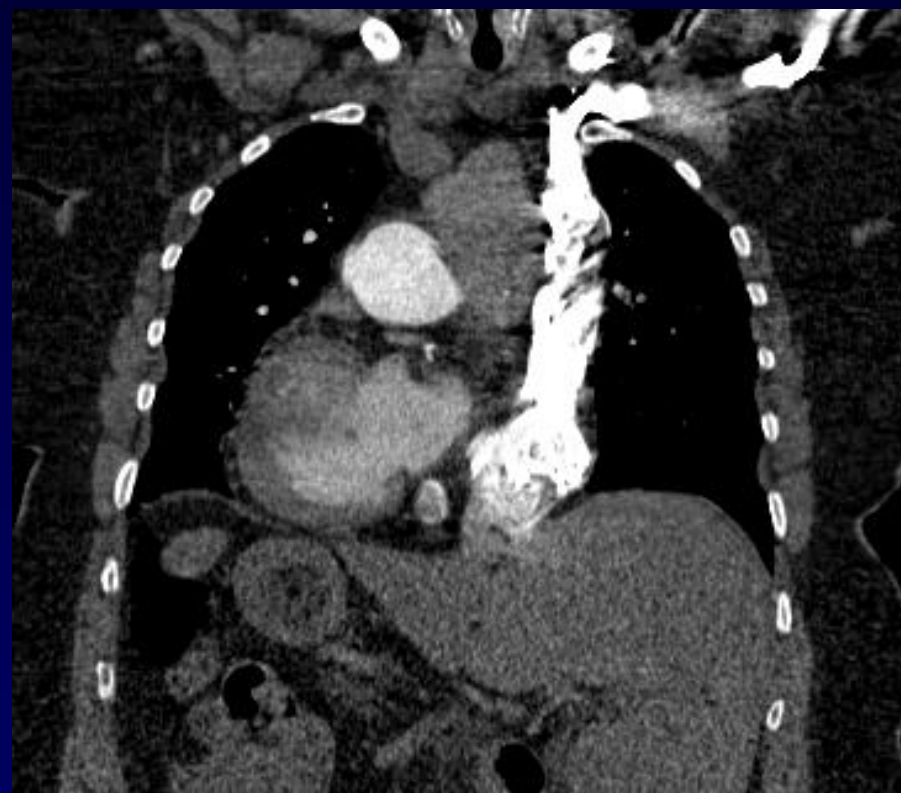

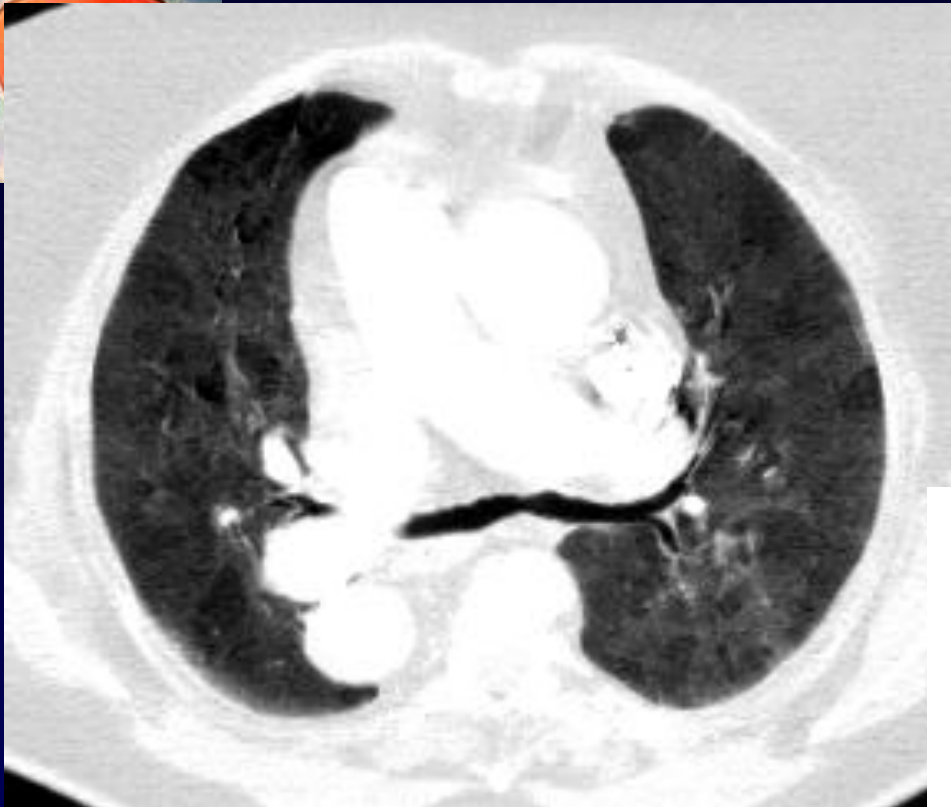

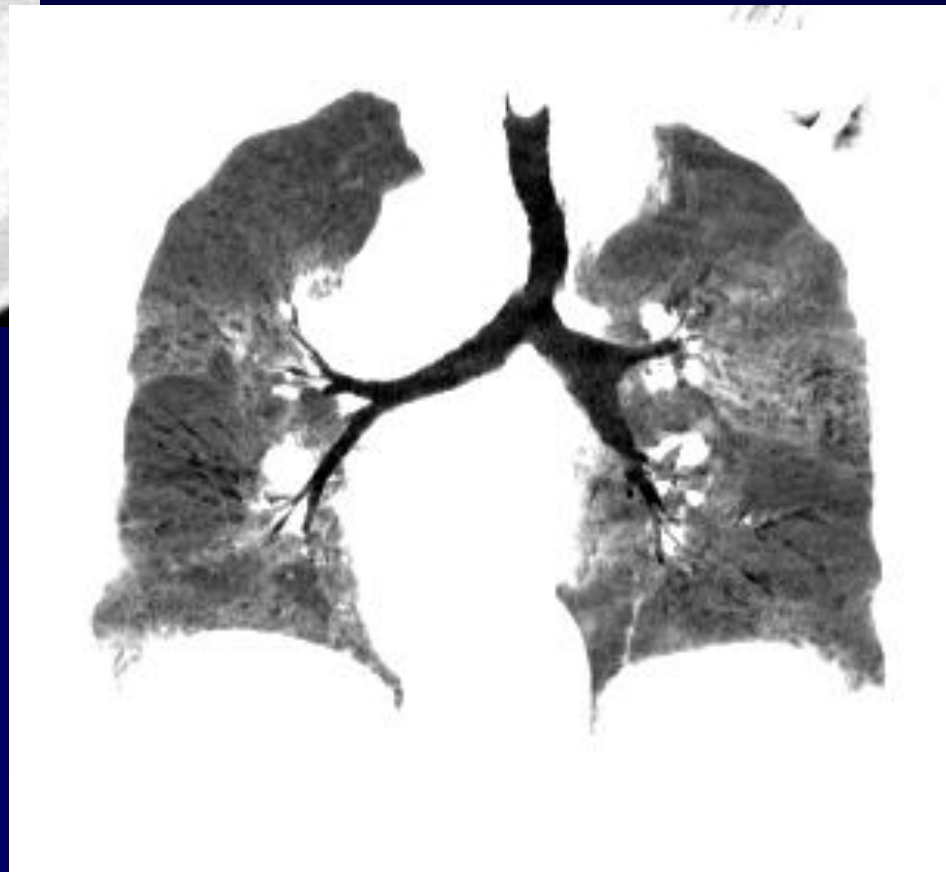

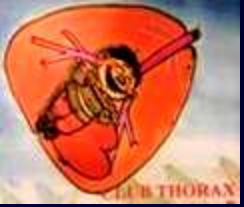

Diagnostic ?



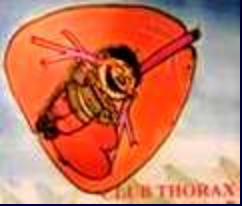

Diagnostic

**Récidive d'embolie pulmonaire
sur cœur pulmonaire chronique
post-embolique**

Situs inversus complet



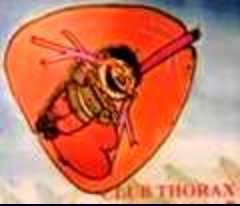

Discussion

EP chronique

Thrombus marginé
dans le tronc intermédiaire



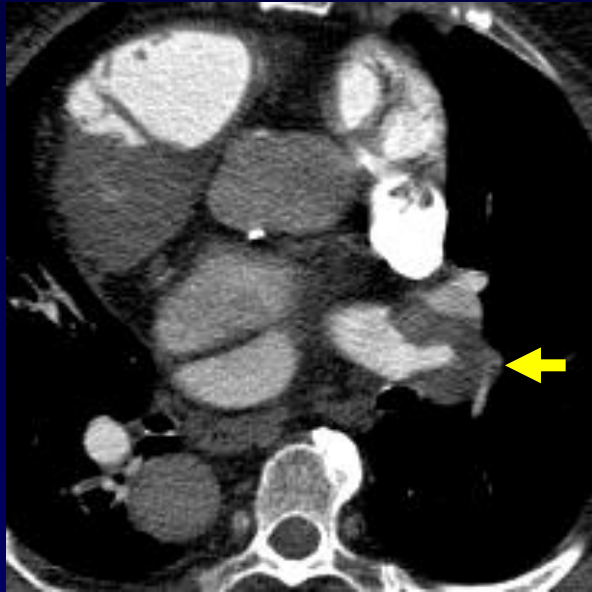

EP récente

Image en « rail »

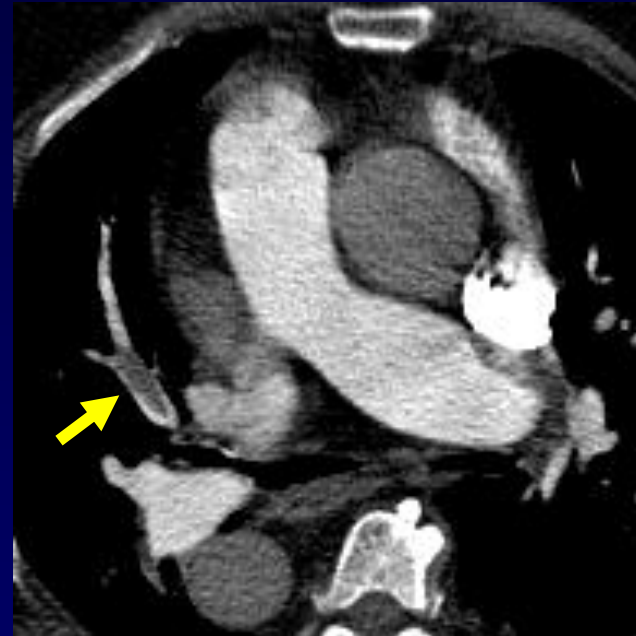

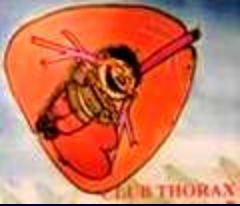

Discussion HTAP

Signes vasculaires

Dilatation du tronc de l'artère pulmonaire et du cœur droit



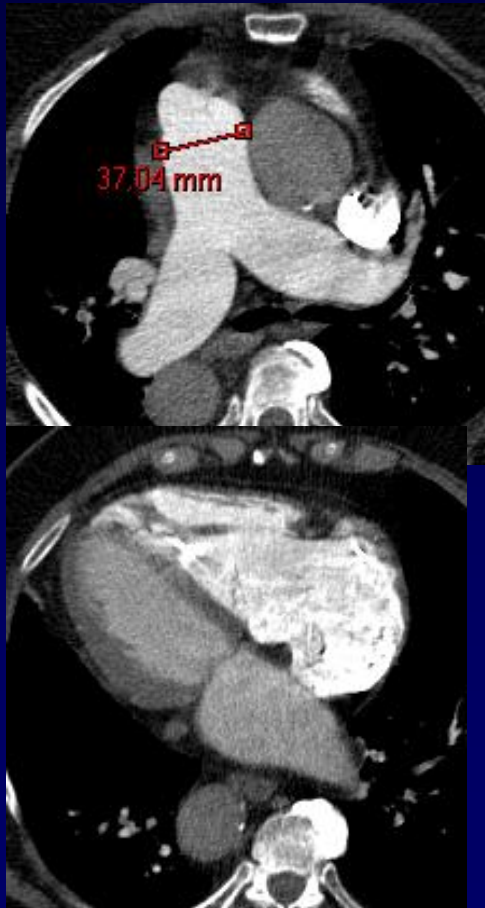

Signes pulmonaires

Perfusion en mosaïque

